SUPPLEMENTARY FIGURE

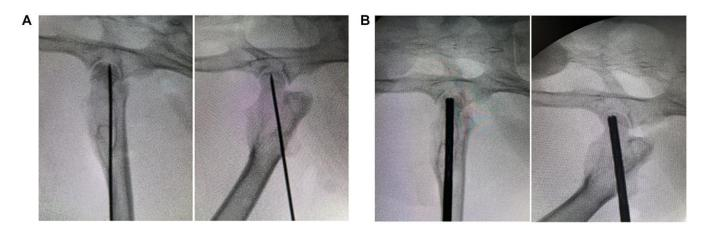

Supplementary Figure 1. X-ray during the animal surgery. (A) Kirschner wire was drilled along the center of the femoral neck; (B) Hollow drill was drilled into the femoral head.